A Study on Association of Urine Cytology as Reported by the Paris System with Histopathology and p53 Expression in Urinary Bladder Epithelial Neoplasms

Pathology Section

SOUMITRA DAS¹, ANADI ROY CHOWDHURY², SUPRIYA BASU³, ABHISEK LATH⁴

ABSTRACT

Introduction: Urinary bladder cancer is the ninth most common cancer worldwide. Urine cytology is a simple yet effective tool for detecting high grade urothelial carcinomas. The grade of the tumour can be detected on histopathology and confirmed by immunohistochemistry as p53 mutations have well established association with invasive urothelial cancers and high grade lesions.

Aim: To evaluate urine cytology as an investigational tool for urothelial carcinomas using The Paris System. The main goal was to evaluate the diagnostic accuracy of this system. The histopathological features and immunohistochemical expression of p53 were evaluated to confirm the diagnosis.

Materials and Methods: This study was a descriptive crosssectional study, conducted in the Department of Pathology in collaboration with the Department of Urosurgery, R.G. Kar Medical College and Hospital, Kolkata, over a time period of 18 months (January 2017-June 2018). The study population comprised patients presenting with haematuria and urinary bladder neoplasm. Preoperative cytological examination of urine was reported as per the Paris System. Results were correlated with Histopathology. Immunochemical estimation of p53 expression was done. Test thresholds were selected for cytology, histopathology and immunohistochemistry. Chi-square tests were performed for correlation between the three tests.

Results: Using Suspicious for High Grade Urothelial Carcinoma (SHGUC) as diagnostic threshold, the sensitivity and specificity of urine cytology in detecting high grade lesions was evaluated to be 89.80% and 69.23% respectively. Immunostaining with p53, keeping 10% positivity in the nuclei as threshold, gave a sensitivity of 89.8% and specificity of 53.85%. Both immunohistochemistry and cytology as reported by The Paris System, were found to be significant in detecting high grade cancers (p<0.05). The tests were also done using other cut-offs and validation of the best threshold was estimated.

Conclusion: Significant association was found between p53 positive cases and cases diagnosed as SHGUC and High Grade Urothelial Carcinoma (HGUC) in cytology as reported by TPS with cases that showed presence of high grade cells on biopsy.

Keywords: High grade urothelial carcinoma, Urothelial carcinoma, Urinary bladder cancer

INTRODUCTION

Urinary bladder cancer is the ninth most common cancer worldwide. The most frequent histologic subtype (>90%) is Urothelial carcinoma [1]. It is more common in males (male: female ratio- 3:1) [2]. The gross appearance of urothelial carcinoma may be exophytic or endophytic. Microscopically, the invasion to sub epithelial tissues proceeds in two stages: (a) invasion of the lamina propria which is difficult to detect and (b) invasion of the muscle layer, which has great significance because of its influence on therapy and prognosis.

Urologists over decades have accepted the limitations of radiological methods for detecting urothelial carcinomas, more so for flat urothelial lesions [3]. However, cytological examination of urinary sediment is now accepted as a part of routine investigation of patients presenting with haematuria, prostatism, or others suggesting urothelial neoplasia [4]. Urine cytology can detect high grade carcinomas as well as carcinoma in-situ, the latter being flat lesion is difficult to diagnose cystoscopically [5].

Despite its relevance as a diagnostic tool, urine cytology has faced great controversy, mostly due to its inherent inability to detect low grade neoplasms. Establishing exact correlations in nomenclature between histological and cytologic findings were also difficult in the past. It also suffered from wide range of sensitivity depending on the grade of the tumour and the questionable standards of specimen collection, preservation, processing. Hence, for practical use, the need for a concise yet specific system to report urine cytology was felt. The main goal was efficient detection of clinically significant urothelial carcinoma, namely HGUC [6]. In late 2015, The Paris System (TPS) for Reporting Urinary Cytology was published which promised an adequately specific system for reporting urine cytology [7].

The p53 is one of the principal antigens, which have been well studied and documented in the immunohistology of urinary bladder [8]. It is a tumour suppressor gene that transcriptionally regulates control on cell cycle [9]. Studies have revealed p53 mutations in 40% to 60% of invasive bladder cancers and established their association with high grade urothelial neoplasm and advanced stage of the disease [10-15]. Owing to the extended half-life of the altered protein product of mutant p53 gene, its accumulation and detection is well experimented and proved by immunohistochemical techniques [16]. The p53 alterations in urothelial carcinomas have also been shown to be predictive of increased sensitivity to chemotherapeutic agents that damage DNA [17,18].

The aim of this study was to evaluate the diagnostic accuracy of urine cytology as per TPS correlating it with the histopathological subtypes and immunohistochemical expression of p53 in urothelial neoplasms and to access the utility of TPS at our resource limited government run institution. Herein we report our experience using this new classification for 18 months.

MATERIALS AND METHODS

It was a descriptive cross sectional study using systematic random sampling design. The study consist size of 75 samples, studied over a period of 18 Months (January 2017-June 2018).

Cases included patients who were clinico-radiologically diagnosed with urothelial neoplasms in the urinary bladder. Excluded categories comprised urothelial carcinomas at other sites like renal pelvis and ureter, mesenchymal tumours, primary adenocarcinomas, pure squamous cell neoplasms and inflammatory conditions of bladder.

Informed written consent was obtained from all the subjects. Medical records, relevant history and clinical data were collected including age, sex, religion, occupation, addiction, dietary factors, literacy, comorbidities, clinical presentation and radiological findings. The dependent variables in this study included urine cytology (reported as per TPS), histopathology and immunohistochemical analysis of expression of p53 mutation.

After approval from the Institutional Ethical Committee (Ethical Clearance number- RMC/4969) the study was initiated. The cases were collected from both the Outdoor and Inpatient Department of Urosurgery. The subjects that presented clinically with symptoms suspicious of urothelial carcinomas like painless, gross haematuria, nocturia, dysuria or urgency of micturition and were diagnosed radiologically (ultrasonography/ CT scan/MRI) with urothelial neoplastic lesions were followed [Table/Fig-1,2].

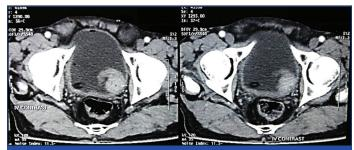

[Table/Fig-1]: Contrast enhanced CT scan, showing a Space Occupying Lesion (SOL) in the Left postero-lateral wall of Urinary Bladder.

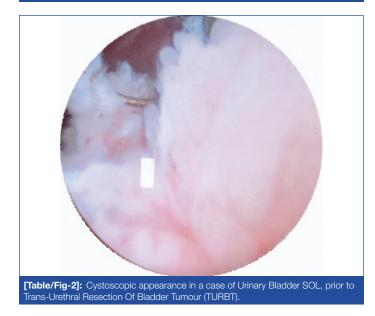

For cytological examination, [19] the early morning mid-stream voided urine samples were collected in a clean glass tube. The samples were centrifuged within 3-5 hours in a graduated Borosilicate glass centrifuge tubes at a speed of 3000 rpm for 10 minutes in Remi's centrifuge machine. The supernatant was poured out and smears from urinary sediment were made on clean, grease free glass slides. The smears were fixed in 95% Alcohol for 2 hours, stained with Papanicolaou stain and examined under light microscope for malignant cells. The slides were screened by four pathologists of the same department. The inter and intra observer variability was insignificant. The cases were assessed as per the criteria stated under TPS and appropriate diagnostic grade were assigned which include:

- Non diagnostic or unsatisfactory,
- Negative for High Grade Urothelial Carcinoma (NHGUC),
- Journal of Clinical and Diagnostic Research. 2019 Oct, Vol-13(10): EC04-EC09

- Atypical Urothelial Cells (AUC),
- Suspicious for High Grade Urothelial Carcinoma (SHGUC),
- High Grade Urothelial Carcinoma (HGUC),
- Low Grade Urothelial Neoplasms (LGUN).

The surgical specimen received was processed and stained with Haematoxylin and Eosin (H&E) and histopathologically evaluated for diagnosis, histological type and grading of Urothelial Carcinoma according to WHO (2016) and AJCC cancer staging (2017).

Immunohistochemical analysis was performed using commercially available mouse monoclonal antibodies for p53 expression in paraffin embedded sections in all cases [20]. The sections taken from the specimen were kept overnight in 10% neutral buffered formalin and thereafter standard steps of paraffin block preparation were initiated. With the help of microtome (Leica-RM2125 RT), ribbon-like sections of 4µ thickness, were cut and floated in warm water (~56°C). These sections were then collected on poly-Llysine coated slides. After deparaffinization and washes in wash buffer, antigen retrieval was done by Microwave method. It was followed by endogenous peroxide-blocking using 3% hydrogen peroxide for 5 minutes at room temperature). Then primary antibody was added (Clone-CELL MARQUE D 07), followed by amplifier and HRP label. Horseradish peroxidase (HRP) is the enzyme which in presence of H_2O_2 and a chromogen (3,3/ Diaminobenzidine tetrahydrochloride-DAB), identified the site of antibody binding by forming a crisp, insoluble, stable, dark brown coloured reaction end product). It was subsequently followed by DAB visualisation and Haematoxylin counterstaining. Cases of Invasive Breast Carcinoma, staining positive for p53 were taken as positive control. Normal urinary bladder epithelium served as the negative controls.

Cytology as per TPS was arranged as NHGUC, AUC [Table/Fig-3], SHGUC [Table/Fig-4], HGUC [Table/Fig-5]. Histopathology categories were Inverted Papilloma [Table/Fig-6], Papillary Urothelial Neoplasm of Low Malignant Potential (PUNLMP) [Table/Fig-7], Low Grade Papillary Urothelial Carcinoma (LGPUC) [Table/Fig-8], High Grade Papillary Urothelial Carcinoma (HGPUC), and Invasive Urothelial Carcinoma (invasive) [Table/Fig-9]. Interpretation of p53 expression- Brown coloured nuclear staining. For reporting, the following scoring protocol was followed: <10%- negative [Table/Fig-10], 10-49%-weakly positive [Table/Fig-11], ≥50%-strongly positive [Table/Fig-12] [15]. As per recommended statistical guidelines for qualitative data, the test diagnostic accuracy was calculated using specific diagnostic thresholds.

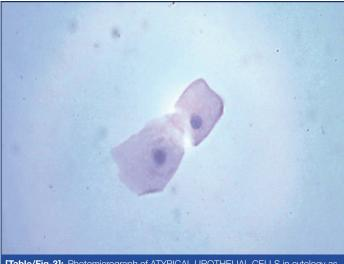

[Table/Fig-3]: Photomicrograph of ATYPICAL UROTHELIAL CELLS in cytology as per TPS (Papanicolaou; 400 X view).

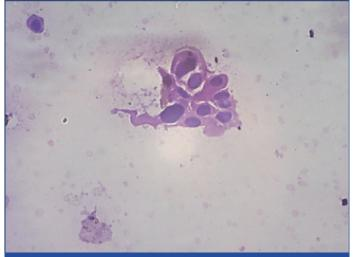

[Table/Fig-4]: Photomicrograph of SHGUC in urine cytology as per TPS (Papanicolaou; 400 X view

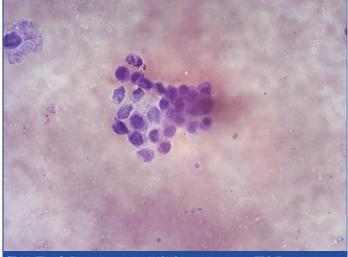

[Table/Fig-5]: Photomicrograph of HGUC in cytology as per TPS (Papanicolaou; 400 X view)

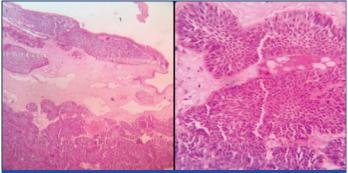

[Table/Fig-6]: Photomicrograph of Histopathology of Inverted Papilloma (Left- H&E; 40 X, right- H&E; 100 X).

STATISTICAL ANALYSIS

Microsoft Excel 2016 was used for data entry and the data analysis was done using Statistical Package for Social Science (SPSS version 25.0). The diagnostic categories for each tests were noted and respective frequencies were obtained. The mean age was calculated to be 60 years. The most common site in bladder was found to be the right lateral wall. The male to female ratio was observed to be 9.7 to 1.

For correlation between the three tests, histopathology was considered as the gold standard test. The diagnostic categories in each tests arranged in the order of lower to higher grade, served as the variables.

Pearson's chi-squared tests were performed for correlation of qualitative data and determine whether there is a significant difference

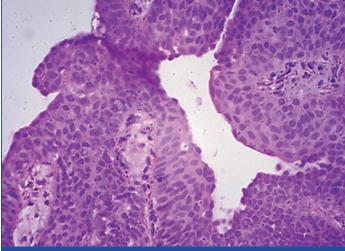

[Table/Fig-7]: Photomicrograph of Histopathology of Papillary Urothelial Neoplasm of Low Malignant Potential (H&E; 400 X).

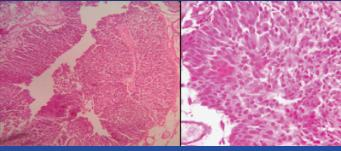

[Table/Fig-8]: Photomicrograph of Histopathology of Low Grade Papillary Urothelial Carcinoma (Left- H&E; 100 X, right- H&E; 400 X).

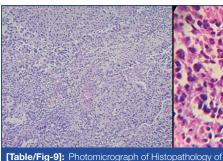

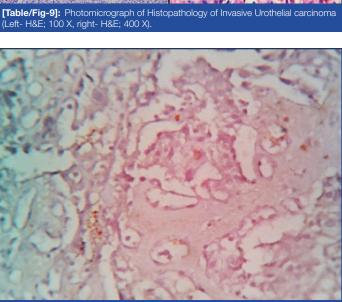

[Table/Fig-10]: Photomicrograph of p53 negative expression in a case of Low grade papillary Carcinoma (100X).

between the expected and observed frequencies in one or more categories. The association between two variables is considered statistically significant if Asymptotic Significance (2-sided) is <0.05 (p-value).

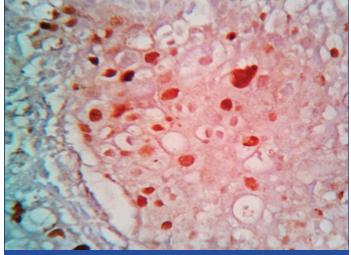

[Table/Fig-11]: Photomicrograph of Weak p53 positivity in a case of Invasive Urothelial Carcinoma (400 X).

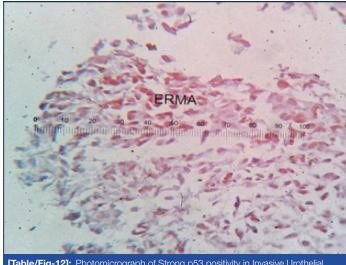

[Table/Fig-12]: Photomicrograph of Strong p53 positivity in Invasive Urothelial Carcinoma (100 X).

RESULTS

Of 75 cases, 65.3% cases (49/75) showed cells eliciting histopathological features of high grade carcinoma [Table/Fig-13]. Urine cytology as reported by TPS showed 69.4% cases having high grade nuclear features, of which, 38.7% were designated as high grade urothelial carcinoma due to greater cellular yield of such cells [Table/Fig-14]. An amount of 74.7% of cases (56/75) stained positively for p53, indicating the presence of high grade cells in the lesion [Table/Fig-15].

Histopathology	Frequency	Percentage	
Inverted papilloma	2	2.70%	
PUNLMP	9	12%	
LGPUC	15	20%	
HGPUC	4	5.30%	
Invasive carcinoma	45	60%	
Total	75	100%	
[Table/Fig-13]: Frequencies of histopathological diagnoses.			

Cytology	Frequency	Percentage	
NHGUC	11	14.60%	
AUC	12	16%	
SHGUC	23	30.70%	
HGUC	29	38.70%	
Total	75	100.00%	
[Table/Fig-14]: Frequencies of cytological diagnoses as per the paris system			

Journal of Clinical and Diagnostic Research. 2019 Oct, Vol-13(10): EC04-EC09

Grades of p53	Intensity Frequency Perce		Percentages	
Negative	<10%	19	25.30%	
Weak positive	10-49%	29	38.70%	
Strong positive	≥50%	27 36%		
Total	tal 75 100%		100%	
[Table/Fig-15]: Frequencies of different grades of p53 immunostaining.				

The distribution of the cases, taking SHGUC as diagnostic threshold of urine cytology, correlated with the histopathology is depicted in [Table/Fig-16]. The table shows eight cases which were falsely positive for high grade in cytology attributable to poor preservation of cells after processing of urine sample leading to morphological distortion and diagnostic dilemma.

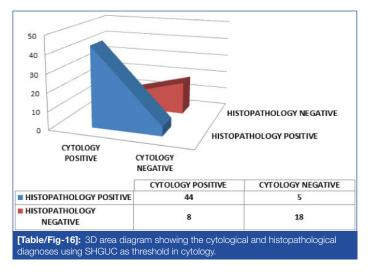

The sensitivity and specificity of urine cytology was calculated to be 89.80% and 69.23% respectively. The positive predictive value was 84.62% and negative predictive value was 78.26%.

The likelihood ratio for a positive report i.e. LR(+) on cytology was computed to be 2.92 (>1), indicating that cytology when reported as per TPS, taking SHGUC as cut-off for positivity, was more likely to give a positive test result in patients with high grade lesion on histopathology than in patients with low grade lesions. The likelihood ratio for a negative result in cytology LR (-) was computed to be 0.15. This value indicates a strong association between having a negative cytology result and having a low grade lesion.

Correlation of p53 with histopathology taking 10% as the cutoff for positivity is depicted in [Table/Fig-17]. The table shows 12 cases which were falsely positive for p53 attributable to the false overexpression of p53 in cases which were not high grade in histopathology. The statistical analysis done by chi-square test revealed that the p-value is <0.05. The correlation of the results of p53 and histopathology when 50% was used as the cut-off was shown in [Table/Fig-18]. The test yielded a low sensitivity of 53.06% and specificity of 96.15%.

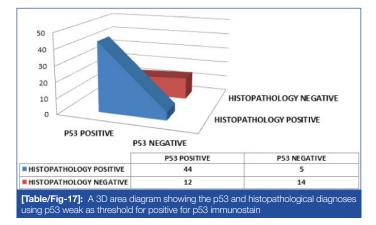

HP status	p53 positive	p53 negative	Total	
HP positive	26	23	49	
HP negative	egative 1 25		26	
Total	27	48	75	
[Table/Fig-18]: The 2x2 contingency table for correlation between p53 and histopathology after using p53 strongly positive as diagnostic thresholds in p53.				

DISCUSSION

Urine is a heterogeneous mixture, containing non solute particles, crystals, microorganisms as well as cells shed from the entire urinary tract along with chemical substances like urea, creatinine, that markedly affect the osmolality of urine. Hence, preservation and distribution of cells throughout the urine volume is not uniform. As per TPS, a urine sample could be called inadequate only if it did not show any finding indicative of any disease process or if urothelial cells are obscured by lubricants, mucin or blood.

TPS has clearly achieved its goal of reducing the rate of "atypical" cells in urine cytology reporting since all reactive changes are included in the category of "negative" urine cytology. Hence, whereas previously, subjects assigned with a diagnosis of "atypical" cells were managed in a way similar to "negative" cases, after the implementation of TPS, the criteria of AUC group becoming clearer, such cases are managed by closer follow-up and evaluation. TPS also cleared the distinction between SHGUC and HGUC. While cellular morphological criteria for both the groups were similar, the difference between them was clearly stated to be the quantity of cells showing such features.

There is a significant association between cytology and histopathology in diagnosing high-grade urothelial carcinoma cases (p<0.05) as observed in this study. Significant association was also noted between p53 and histopathology in diagnosing high grade urothelial carcinoma cases (p=0.001).

The parameters of diagnostic accuracy with different cut-off for cytology were compared with previous studies and tabulated in [Table/Fig-19,20]. These were found to be concordant with studies by Hassan M et al., and Roy M et al., but non concordant with Rohilla M et al., presumably due to restricted sample collection in this study [21-23].

Studies	Sample size	Male: female ratio	Median age (years)	
This study	75	9.7 to 1		
Hassan M et al., [21]	124	2.4 to 1	73.8	
Roy M et al., [22]	97	9.8 to 1	56.7	
Rohilla M et al., [23]	1396	3.7 to 1	54	
Chan E et al., [24]	Chan E et al., [24] 188			
Table (Fig. 10). Table comparing the statistical figures of the present study with				

[Iable/Fig-19]: Table comparing the statistical figures of the present study with previous studies.

Variables	This study	Hassan M et al., [21]	Roy M et al., [22]	Rohilla M et al., [23]	Chan E et al., [24]
Positive predictive value	84.6%	93.6%	89.5%	94.8%	90.3%
Negative predictive value	78.30%	67.5%	70%	32.2%	88.9%
Sensitivity	89.8%	63.7%	80.9%	70.5%	62.2%
Specificity	69.2%	94.5%	82.4%	78.4%	97.8%
Positive likelihood ratio	2.92	11.7	4.59	3.26	28.8
Negative likelihood ratio	0.15	0.38	0.23	0.38	0.39
Diagnostic accuracy	82.67	77.4	81.4	71.7	89.1
[Table/Fig-20]: Table comparing the statistical parameters of the present study that of previous studies, when SHGUC is taken as the threshold for positivity in cytology.					

Taking SHGUC as cut-offs for positive in cytology, the study was found to be in accordance with studies of Chan E et al., [24] and Roy M et al., [22] respectively hence SHGUC can be considered a better cut-off for positive cytology.

For correlation between p53 and histopathology, the first cut-off chosen for positivity in immunochemical examination is p53 weak positive (10-49%) which was in accordance to a study by Salinas Sánchez AS et al., and Erill N et al., [25,26]. Hence week positivity of p53 can be chosen as a cut-off for immunohistochemistry.

ROC curve was prepared for visually describing the intrinsic accuracy of the test [Table/Fig-21]. The chance diagonal line was drawn joining coordinates (0, 0) and (1,1). The black line joining coordinates (0,0) and (1,1) is known as the chance diagonal. The coordinate (0,1) is known as point 'C'. as per statistical measures, the diagnostic point in the test graph which is farthest from the chance diagonal and closest to point 'C' is considered as the best diagnostic threshold. Hence, from the graph of cytology (Blue), the best diagnostic cut-off for positivity is SHGUC. This was in accordance with study by Fite JJ et al., [27].

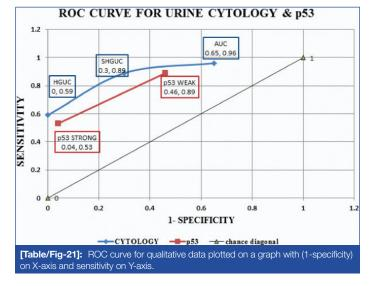

In this study, p53 immunohistochemical marker was correlated with the high grade cases on histopathology. This indicated a greater association of p53 status with a poor prognosis and increased rates of progression to invasive forms in urothelial carcinomas.

LIMITATION

This study have few limitations. Urine cytology could not specifically diagnose the low grade neoplasms and were reported as the absence of high grade tumour cells. Overall specificity of urine cytology was less, which indicated false reporting of atypical cells in cytology, attributable to the poor preservation of cell morphology after specimen collection. The increased number of false positives in p53 staining could be attributed to artefactual deposition of stains in the tissue sections. The study was also limited by smaller sample size, hospital study bias and minimal infrastructural facilities.

CONCLUSION

Overall, significant association was found between p53 positive cases and cases diagnosed as SHGUC and HGUC in cytology as reported by TPS with cases that showed presence of high grade cells on histopathological examination.

FUTURE RECOMMENDATIONS

Awareness is needed among the treating physicians regarding the ease of using urine cytology as a test modality to approach patients presenting with symptoms suggestive of urothelial carcinoma, especially among low socio economic groups. With the advent of TPS, there are clear cut guidelines making treatment simpler. Patients should also be followed-up more closely and offered active interventions to eradicate invasive and recurrent tumours.

ACKNOWLEDGEMENTS

The present authors acknowledge Professor Tushar Kanti Das for his guidance and constant support.

REFERENCES

- Sauter G. Bladder cancer. In: Stewart BW, Wild CP, editors. World Cancer Report 2014. Lyon: International Agency for Research on Cancer; 2014. p. 444-52.
- [2] Williams NS, Bulstrode CJK, O'Connell PR. Bailey & Love's Short practice of Surgery. 26th edition. London, New York: CRC Press; 2013. p. 1332.
- [3] Murphy WM. Current status of urinary cytology in the evaluation of bladder neoplasms. Hum Pathol. 1990;21(9):886-96.
- [4] Mckenney JK. Bladder. In: Goldblum JR, Lamps LW, Mckenney JK, Myers JL. Rosai and Ackerman's Surgical Pathology. 11th edition. Philadelphia: Elsevier; 2018. p. 1073.
- [5] Raab SS. Urine cytology. In: Gray W, Kocjan G. Diagnostic Cytopathology. 3rd edition. London: Churchill Livingstone; 2010. p. 381-90.
- [6] Wojcik EM, Pambuccian SE. Pathogenesis of Urothelial Carcinoma. In: Rosenthal DL, Wojcik EM, Kurtycz DF. The Paris System for Reporting Urinary Cytology. Switzerland: Springer International Publishing; 2016. p. 1.
- [7] Rosenthal DL, Wojcik EM, Kurtycz DF. The Paris System for Reporting Urinary Cytology. Switzerland: Springer International Publishing; 2016. p. viii.
- [8] Netto GJ, Epstein JI. Immunohistochemistry of the Prostate, Bladder, Kidney, and Testis. In: Dabbs D. Diagnostic Immunohistochemistry Theranostic and Genomic applications. 3rd edition. Philadelphia: Elsevier; 2010. p. 621.
- [9] Sengupta S, Harris CC. p53: Traffic cop at the crossroads of DNA repair and recombination. Nat Rev Mol Cell Biol. 2005;6:44.
- [10] Fujimoto K, Yamada Y, Okajima E, Kakizoe T, Sasaki H, Sugimura T, et al. Frequent association of p53 gene mutation in invasive bladder cancer. Cancer Res. 1992;52:1393.
- [11] Miyamoto H, Kubota Y, Shuin T, Torigoe S, Hosaka M, Iwasaki Y, et al. Analyses of p53 gene mutations in primary human bladder cancer. Oncol Research Featuring Preclinical and Clinical Cancer Therapeutics. 1993;5:245-49.
- [12] Sarkis AS, Bajorin DF, Reuter VE, Herr HW, Netto G, Zhang ZF, et al. Prognostic value of p53 nuclear overexpression in patients with invasive bladder cancer treated with neoadjuvant MVAC. J Clin Oncol. 1995;13(6):1384-90.
- [13] Sarkis AS, Dalbagni G, Cordon-Cardo C, Melamed J, Zhang ZF, Sheinfeld J, et al. Association of p53 nuclear overexpression and tumor progression in carcinoma in situ of the bladder. J Urol. 1994;152:388.

- [14] Lianes P, Orlow I, Zhang ZF, Oliva MR, Sarkis AS, Reuter VE, et al. Altered patterns of MDM2 and TP53 expression in human bladder cancer. J Natl Cancer Inst. 1994;86(17):1325.
- [15] Roychowdhury A, Dey RK, Bandyapadhyay A, Bhattacharya P, Mitra RB, Dutta R. Study of mutated p53 protein by immunohistochemistry in urothelial neoplasm of urinary bladder. Journal of The Indian medical Association. 2012;110(6):393.
- [16] Brunner A, Verdorfer I, Prelog M, Mayerl C, Mikuz G, Tzankov A, et al. Largescale analysis of cell cycle regulators in urothelial bladder cancer identifies p16 and p27 as potentially useful prognostic markers. Pathobiol. 2008;75(1):25.
- [17] Muro XG, Condom E, Vigues F, Castellsague X, Figueras ABS, Sola JBS, et al. p53 and p21 expression levels predict organ preservation and survival in invasive bladder carcinoma treated with a combined-modality approach. Cancer. 2004;100:1859-67.
- [18] Tzai TS, Tsai YS, Chow NH. The prevalence and clinicopathologic correlate of p16INK4a, retinoblastoma and p53 immunoreactivity in locally advanced urinary bladder cancer. UrolOncol. 2004;22:112.
- [19] Koss LG, Melamed MR. Koss' Diagnostic Cytology and its histopathologic bases. 5th ed. New York: Lippincott Williams and Wilkins; 2006. p. 744-49.
- [20] Jackson P, Blythe D. Immunohistochemical techniques. In: Bancroft JD, Suvarna SK, Layton C. Theory and practice of histological techniques. 7th ed. UK: Churchill Livingstone Elsevier Publication; 2013. p. 395-98.
- [21] Hassan M, Solanki S, Kassouf W, Kanber Y, Caglar D, Auger M, et al. Impact of Implementing the Paris System for Reporting Urine Cytology in the Performance of Urine Cytology: A Correlative Study of 124 Cases. Am J Clin Pathol. 2016;146(3):384-90.
- [22] Roy M, Kaushal S, Jain D, Seth A, Iyer VK, Mathur SR. An institutional experience with The Paris System: A paradigm shift from ambiguous terminology to more objective criteria for reporting urine cytology. Cytopathol. 2017;28(6):509-15.
- [23] Rohilla M, Singh P, Rajwanshi A, Gupta N, Srinivasan R, Dey P, et al. Cytohistological correlation of urine cytology in a tertiary centre with application of the Paris system. Cytopathology. 2018;29(5):436-43.
- [24] Chan E, Balassanian R, Tabatabai ZL, Lou H, Vohra P. Improved diagnostic precision of urine cytology by implementation of the Paris system and the use of cell blocks. Cancer Cytopathol. 2018;126(9):809-16.
- [25] Salinas-Sánchez AS, Atienzar-Tobarra M, Lorenzo-Romero JG, Sánchez-Sánchez F, Giménez-Bachs JM, Donate-Moreno MJ, et al. Sensitivity and specificity of p53 protein detection by immunohistochemistry in patients with urothelial bladder carcinoma. Urol Int. 2007;79(4):321-27.
- [26] Erill N, Colomer A, Verdú M, Román R, Condom E, Hannaoui N, et al. Genetic and immunophenotype analyses of TP53 in bladder cancer: TP53 alterations are associated with tumor progression. Diagn Mol Pathol. 2004;13(4):217-23.
- [27] Fite JJ, Rosenthal DL, VandenBussche CJ. When words matter: A "suspicious" urinary tract cytology diagnosis improves patient follow-up among non urologists. Cancer Cytopathol. 2018;126(4):282-88.

PLAGIARISM CHECKING METHODS: [Jain H et al.]

• Plagiarism X-checker: May 24, 2019

iThenticate Software: Sep 12, 2019 (8%)

• Manual Googling: Aug 14, 2019

PARTICULARS OF CONTRIBUTORS:

- 1. Third Year Postgraduate Trainee, Department of Pathology, R.G. Kar Medical College and Hospital, Kolkata, West Bengal, India.
- 2. Associate Professor, Department of Pathology, R.G. Kar Medical College and Hospital, Kolkata, West Bengal, India.
- 3. Professor, Department of Urosurgery, R.G. Kar Medical College and Hospital, Kolkata, West Bengal, India.
- 4. Third Year Postgraduate Trainee, Department of Pathology, R.G. Kar Medical College and Hospital, Kolkata, West Bengal, India.

NAME, ADDRESS, E-MAIL ID OF THE CORRESPONDING AUTHOR:

Dr. Anadi Roy Chowdhury,

Swades Apartment, Flat B4, 61 James Long Sarani, P.O. Thakur Pukur, Kolkata-700063, West Bengal, India. E-mail: anadi_rc@yahoo.co.in

AUTHOR DECLARATION:

- Financial or Other Competing Interests: No
- Was Ethics Commettee Approval obtained for this study? Yes
- Was informed consent obtained from the subjects involved in the study? Yes
- For any images presented appropriate consent has been obtained from the subjects. Yes

Date of Submission: May 23, 2019 Date of Peer Review: Jun 12, 2019 Date of Acceptance: Aug 17, 2019 Date of Publishing: Oct 01, 2019

ETYMOLOGY: Author Origin